

CLINICAL PRACTICE GUIDELINE Guideline coverage includes NICU KEMH, NICU PCH and NETS WA

Subgaleal Haemorrhage (SGH) Detection and Management in the Newborn

This document should be read in conjunction with the Disclaimer

Definition and Incidence

- Subgaleal Haemorrhage (SGH) is an accumulation of blood in the loose connective tissue of the subgaleal space.
- Most catastrophic complication of instrumental delivery and, while rare, is associated with significant morbidity and mortality. Early recognition with a low threshold of suspicion is essential to initiate timely and effective management.

Background

- Naegele first described SGH in 1819.
- SGH can occur following normal birth, forceps delivery or caesarean section, most frequently follows vacuum assisted birth. The incidence has been estimated approximately as 1 in 2500 spontaneous vaginal deliveries without the use of vacuum or forceps, and a 10-fold increase is reported with the use of forceps. SGH is associated with 12-25% mortality due to potential of hypovolemic shock with 20-40% neonatal blood volume shifting into subgaleal space.

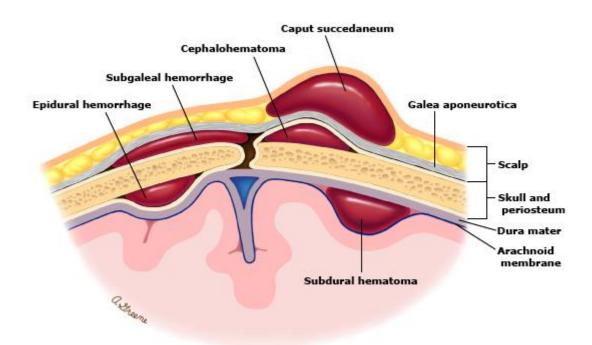

Figure 1: Extracranial haemorrhage in a newborn

Risk Factors

Vacuum extraction: SGH is often preceded by a difficult vacuum extraction with either *incorrect positioning of the cup, prolonged extraction time (>20 minutes), >3 pulls or >2 cup detachments or failed vacuum extraction.* Boo and colleagues also showed that nulliparity (adjusted OR 4.0), 5 minute Apgar score < 8, (OR 5.0), cup marks on the sagittal suture (OR 4.4), leading edge of cup < 3cm from anterior fontanelle (OR 6.0) or failed vacuum extraction (OR 16.4) were significant risk factors for SGH.

Other Risk Factors

Maternal factors: PROM >12 hours, maternal exhaustion and prolonged second stage, previous high or mid cavity forceps delivery.

Neonatal factors: Macrosomia, neonatal coagulopathy (Vitamin K deficiency, Factor VIII deficiency, Factor IX deficiency), low birthweight, male sex (2:1 to 8:1), low Apgar scores (< 8 at 5 minutes), need for resuscitation at birth and cord blood acidosis, fetal malpresentation.

Pathophysiology

Tractional and rotational forces with the use of vacuum extraction can result in rupture of veins and haemorrhage into different layers of the scalp. Most significantly, SGH may result from rupture of **emissary veins** into the subgaleal space. May be associated with perinatal hypoxia.

Recognition of SGH

Local Signs:

- Early recognition in crucial for survival. Combination of inspection and palpation to confirm SGH.
- Diffuse, fluctuant swelling of head which may shift with movement. Palpation of the scalp has been described as a **leather pouch filled with fluid**.
- As the haemorrhage extends, elevation and displacement of the ear lobes and peri orbital oedema (puffy eyelids) can be observed.
- Irritability and pain on handling will be noted.
- Days later bruising appears behind the ears and or the eyelids.

Systemic Signs:

- Signs consistent with hypovolemic shock: tachycardia, tachypnoea, dropping haematocrit on blood gases, increasing lactates or worsening acidosis, poor activity, pallor, hypotension and acidosis. Neurological dysfunction and seizures are a late sign. Ischemic end organ damage to liver or kidneys can manifest as worsening liver and renal function and this is a poor prognostic indicator.
- 6% of SGH cases are asymptomatic, 15-20% are mild, 40-50% are moderate and 25-33% are severe. Profound shock can occur rapidly with blood loss.

Differential Diagnosis (refer to Figure 1)

- Cephalhaematoma: well demarcated and does not cross suture lines. SGH crosses suture lines.
- Caput succedaneum: An oedematous collection of serosanguinous fluid in the subcutaneous scalp layer. A caput has distinct borders, doesn't enlarge and is not fluctuant. It is located where the vacuum was positioned,

usually at the presenting part of the scalp. It typically resolves within 12-18 hours and there are no complications beyond a circular area of bruising.

• **Chignon (artificial caput succedaneum):** A collection of interstitial fluid and small haemorrhages that occur under the vacuum cap. It may cross suture lines, is most obvious after immediate removal of the cap and is firm in consistency. It starts resolving within an hour of birth and should completely resolve within 18 hours. There is no long term significance for the newborn.

Initial Action: In the Delivery Suite and Postnatal Wards

• Administer intramuscular vitamin K as soon as possible. RANZCOG recommendations

Level 1 surveillance (minimum for all infants delivered by instrumental delivery)

- Baseline observations (activity, colour, heart rate, respiratory rate, blood pressure and head circumference) at one hour.
- Avoid hats/ bonnets (or remove frequently) to note head shape (increase in head circumference by 1cm may suggest 40mL blood seepage into subgaleal space).
- Clinical concerns (to increase observation frequency/ escalate to Level 2 surveillance).

Level 2 surveillance

(Indicated: if vacuum extraction time total >20 minutes and/or > 3 pulls and/or > 2 cup detachments, clinical concerns from level 1 surveillance, at clinician's request)

- Take cord blood (acid base status, pH, and lactate).
- Hematocrit/ FBP and platelet count.
- Hourly observations for first 2hrs, then 2hrly for next 6hrs. Can extend observations for at least first 12-24 hours, consider saturation monitoring.
- Document activity, colour, heart rate, respiratory rate, blood pressure, head size and shape, location and nature of swelling.

Level 3 surveillance

(**Indications:** clinical suspicion of SGH immediately following delivery, clinical concerns on Level 2 surveillance)

• Urgent review by paediatric senior registrar or consultant paediatrician. If SGH confirmed, consider admission to special care nursery.

Immediate Investigations:

- Full blood picture and Coagulation profile: On admission and repeated at clinical team's discretion. Up to 81% of neonates with SGH may develop coagulopathy.
- Group & blood x match (notify blood bank). Refer to Transfusion Medicine Policy: Major Haemorrhage and Urgent Transfusion Requests and Neonatal Critical Bleeding Protocol.
- Venous/capillary gas including lactate and base excess, electrolytes (2-4 hourly).
- Maintain blood glucose level > 2.6 mmol/L.

In the Neonatal Nursery

The basis of effective management is aggressive resuscitation to restore blood volume, provide circulatory support, correction of acidosis and coagulopathy.

See Neonatal Critical Bleeding Protocol

Above investigations to be carried out after insertion of a peripheral intravenous access, which should be left indwelling for 12 hours if baby remaining in nursery.

Ongoing Monitoring

- Continuously monitor heart rate, respiration, oxygen saturation and blood pressure (non-invasively if no arterial line) at least for the first 24 hours.
- Continue to assess capillary refill and peripheral perfusion.
- Regularly observe and palpate scalp swelling to assess for continuing blood loss, change in head shape or head circumference (measure head circumference hourly for the first 6-8 hours of life), change in colour, displacement of ears.
- Volume replacement: 20 mL/kg of normal saline, if severe hypovolemia, request for urgent O negative blood and FFP. Refer to Neonatal Critical Bleeding Protocol.
- Monitor urine output.
- Repeat FBC and coagulations studies, (4-6 hours after initial assessment).
- If coagulation studies are abnormal then correct with 20mLs/kg of Fresh Frozen Plasma. Consider giving Cryoprecipitate 5mLs/kg, if there is continued bleeding or the fibrinogen level are less than 1.5 g/l. Discuss with on call haematologist about the need for use of recombinant factor VIIa.
- If thrombocytopaenic, consider platelet transfusion (if platelet count<50).
- Inotropes, vasopressors and multiple packed red cell transfusions may be required for severe cases of shock.
- Ongoing assessment for jaundice.

Recognition of Hypovolaemia

Pointers to significant volume loss include:

- A high or increasing heart rate (> 160 bpm), low or falling haemoglobin or haematocrit, poor peripheral perfusion with slow capillary refill (>3 seconds), low or falling blood pressure (MBP < 40 mmHg in a term baby), presence of or worsening of a metabolic acidosis.
- Consideration of a functional bedside echocardiography (by the attending neonatologist) can be useful in assessment of volume status. Small systemic veins and low ventricular filling volumes can be pointers to hypovolaemia.

Consider Elective Intubation and Ventilation for Worsening Shock. Look for concomitant injuries:

- Hypoxic ischaemic encephalopathy occurs in 62-72% of SGH. Brain trauma resulting in cerebral oedema and/or intracranial hemorrhage occurs in 33-40%.
- Less common: subdural hematoma, dural tear with herniation, superior sagittal sinus rupture, pseudomeningocoele and encephalocoele, and subconjunctival and retinal haemorrhage. Elevated intracranial pressure (ICP)

from the SGH mass effect is reported. Skull fractures may be associated. Once stabilized, consider neuroimaging (cranial ultrasound or MRI).

Communication with Parents:

- Keep parents informed and obtain consent for the administration of blood products.
- Reassure and keep communication open and honest.

Implications for Transport

- Assess and stabilize respiratory status.
- Assess head and skull for abrasion, ecchymosis, and swelling.
- Measure head circumference.
- Obtain laboratory studies: blood gas, type and cross, FBP, and coagulation studies.
- Establish intravenous access, umbilical lines when appropriate.
- Identify availability of blood products.
- Communicate status and plan of care with parents.
- Communicate status with transport team and/or referral facility/physician.
- Continue frequent assessment of vital signs, respiratory status, head examination, and laboratory studies including blood gases, haematocrit, base excess and electrolytes.

References

- 1. Lee SJ, Kim JK, Kim SJ. The clinical characteristics and prognosis of subgaleal hemorrhage in newborn. Korean J Pediatr. 2018 Dec; 61(12):387-391.
- 2. Assad M, Spaight M, Sink D, Martin J. Early recognition and management of fetal head trauma with massive subgaleal haemorrhage. J Neonatal Perinatal Med. 2018; 11(4):433-438.
- Boo NY, Foong KW, Mahsy ZA, Yong SC, Jaafar R. Risk factors associated with subaponeurotic haemorrhage in full term infants exposed to vacuum extraction. Br J Obstet Gynaecol, 2005: 112; 1516-21
- 4. State Coroner South Australia. Finding of Inquest 36/2009 (1762/2006, 0493/2007), 2010.
- Krispin E, Aviram A, Salman L, Chen R, Wiznitzer A, Gabbay-Benziv R. Cup detachment during vacuum-assisted vaginal delivery and birth outcome. Arch Gynecol Obstet. 2017 Nov; 296(5):877-883.
- 6. Struass T, Kenet G, Schushan-Eisen I, Mazkereth R, Kuint J. Rescue recombinant activated factor VII for neonatal subgaleal hemorrhage. Isr Med Assoc J. 2009; 11: 639–40.
- Shah NA, Wusthoff CJ. Intracranial Hemorrhage in the Neonate. Neonatal Netw. 2016; 35(2):67-71.
- 8. Schierholz E, Walker SR. Responding to traumatic birth: subgaleal hemorrhage, assessment, and management during transport. Adv Neonatal Care. 2014 Oct 14 Suppl 5:S11-5.
- Michael J Colditz, Melissa M Lai, David W Cartwright and Paul B Colditz Subgaleal haemorrhage in the newborn: A call for early diagnosis and aggressive management. Journal of Paediatrics and Child Health 51 (2015) 140–146
- Royal Australian and New Zealand College of Obstetricians and Gynaecologists. Prevention, Detection and Management of Subgaleal Haemorrhage in the Newborn Royal Australian and New Zealand College of Obstetricians and Gynaecologists. 2009. Available from: http://www.ranzcog.edu.au/college-statements-guidelines.html [accessed July 2019; noted under review].

Related WNHS policies, procedures and guidelines

Transfusion Medicine: Major Haemorrhage and Urgent Transfusion Requests Neonatal Clinical Guideline: Critical Bleeding Protocol

Document owner:	Neonatal Directorate Management Committee		
Author / Reviewer:	Neonatal Directorate Management Committee		
Date first issued:	December 2015		
Last reviewed:	11 th July 2019	Next review date:	11 th July 2022
Endorsed by:	Neonatal Directorate Management Committee	Date endorsed:	23 rd July 2019
Standards Applicable:	NSQHS Standards: 1 Covernance, 7 Blood Management, 8 Acute Deterioration		
Printed or personally saved electronic copies of this document are considered uncontrolled. Access the current version from the WNHS website.			